

ReCare



Patient: Helen Black



Home

Results

MPL

Prog Notes

Corresp

Reference

Insurance

# Physical Exam

H P I

P E

D X

O R D

Normal

- ☐ Constitutional
- ☐ Eyes
- ☐ ENT, mouth
- ☐ Neck
- ☐ Respiratory
- ☒ Cardiovascular
- ☐ Chest
- ☐ Gastrointestinal
- ☐ Genitourinary

Cardiovascular

- ☒ Reg. Rate
- ☒ Reg. Rhythm
- ☒ Murmur
- ☐ Grind
- ☐ Rub
- ☒ S3
- ☐ S4
- ☐ Normal S1
- ☐ Normal S2

FIG. 1 (PRIOR ART)

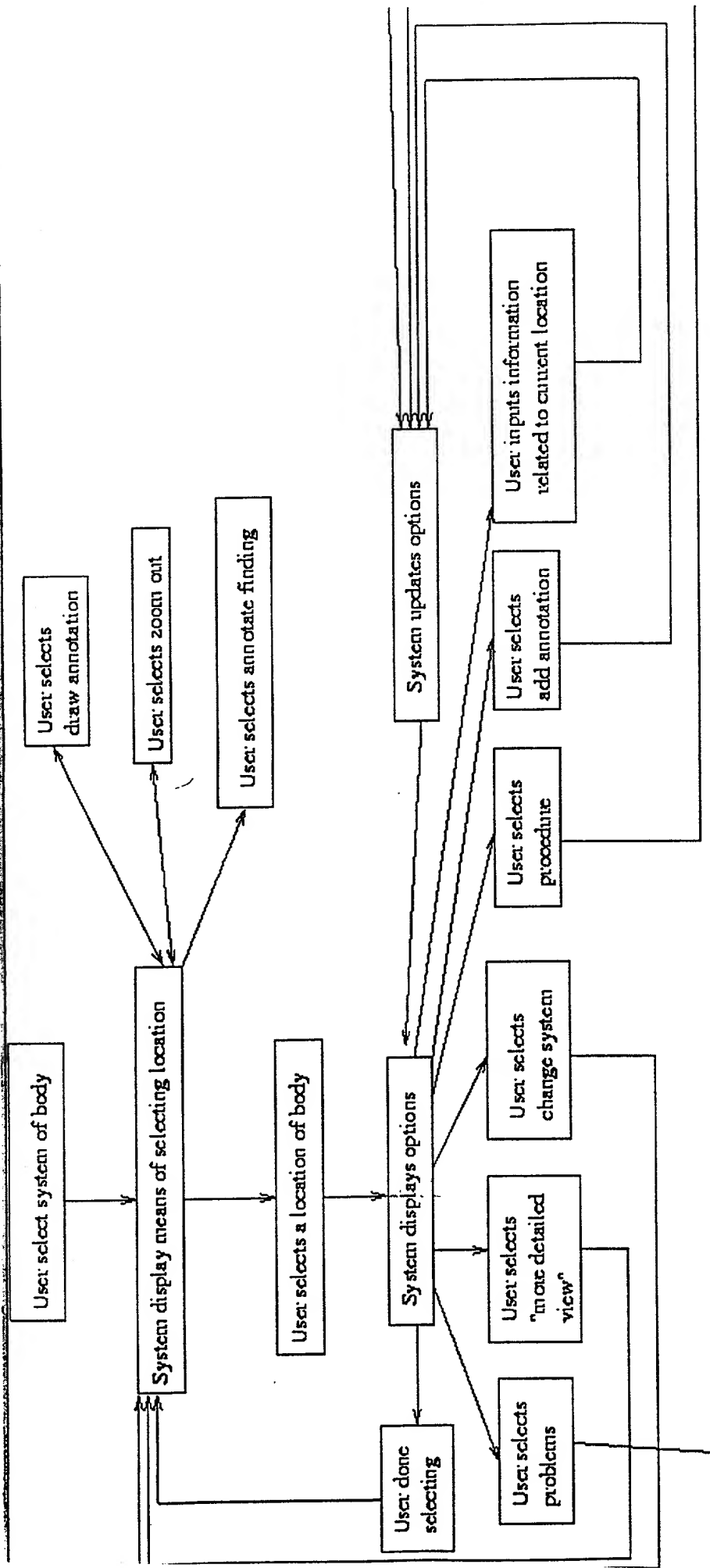

FIG. 2

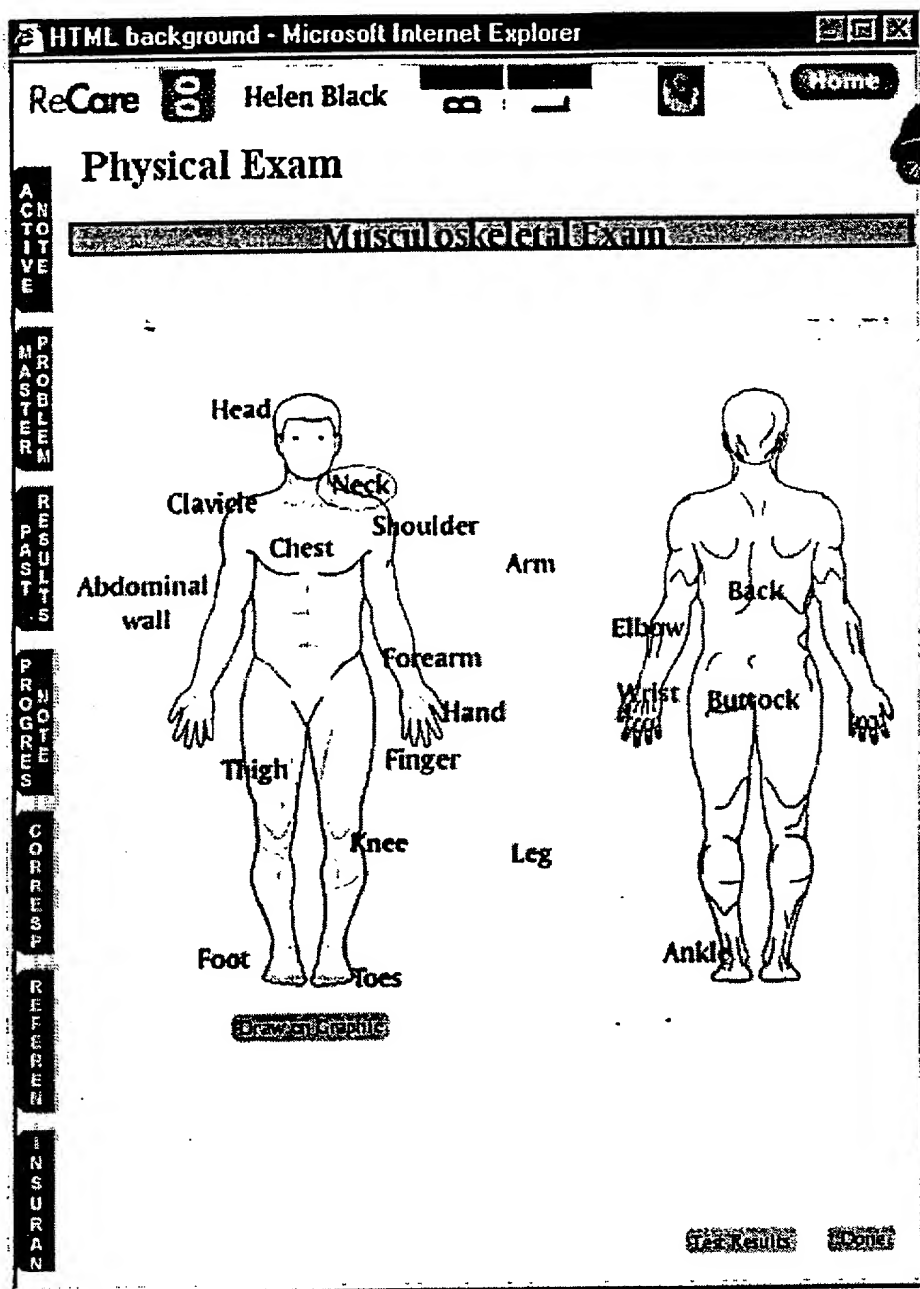

FIG. 3

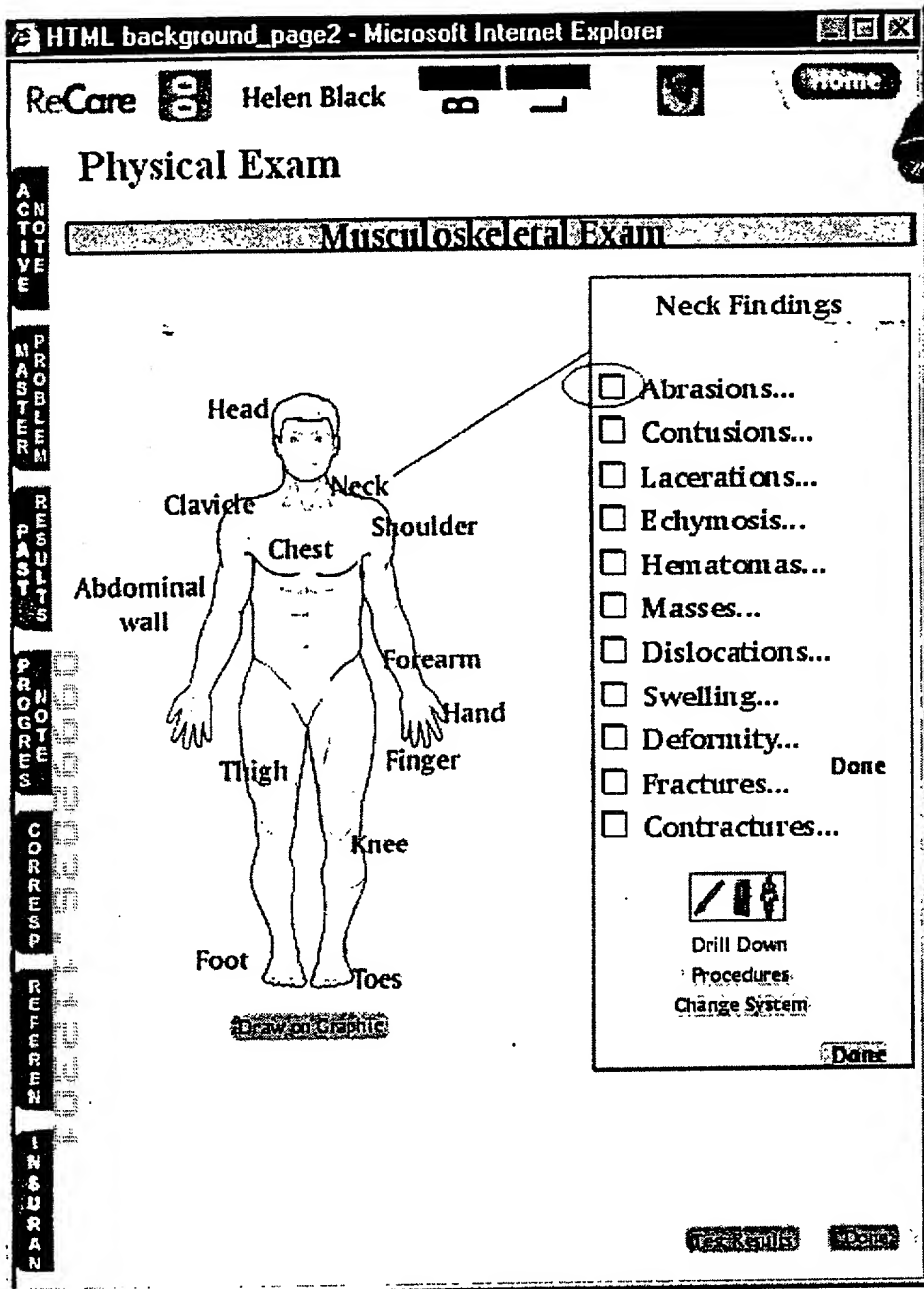

FIG. 4

ReCore Helen Black

# Physical Exam

## Musculoskeletal Exam



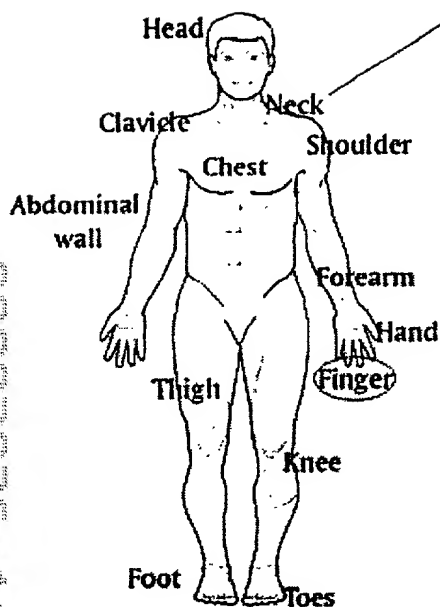

### Neck Findings

- ☒ Abrasions...
- ☐ Contusions...
- ☐ Lacerations...
- ☐ Echinosis...
- ☐ Hematomas...
- ☐ Masses...
- ☐ Dislocations...
- ☐ Swelling...
- ☐ Deformity...
- ☐ Fractures... Done
- ☐ Contractures...



Drill Down

Procedures

Change System

Done

☒ Abrasions of Neck

Back Results

Done

FIG. 5

ReCare



Helen Black

Home

## Physical Exam

### Musculoskeletal Exam

ACTIVE  
PROBLEM  
RESULTS  
PROGRESS  
CORRESP  
REFERENCE  
INSURANCE



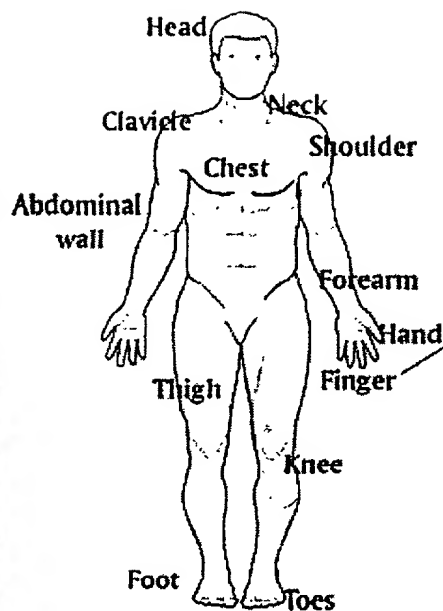

Draw on Graphic

#### Left Finger Findings

- ☐ Abrasions...
- ☐ Contusions...
- ☐ Lacerations...
- ☐ Echinosis...
- ☐ Hematomas...
- ☐ Masses...
- ☐ Dislocations...
- ☐ Swelling...
- ☐ Deformity...
- ☐ Fractures...
- ☐ Contractures...
- ☐ Stiffness...
- ☐ Tenderness...



Change System

Done

☒ Abrasions of Neck

Back

Done

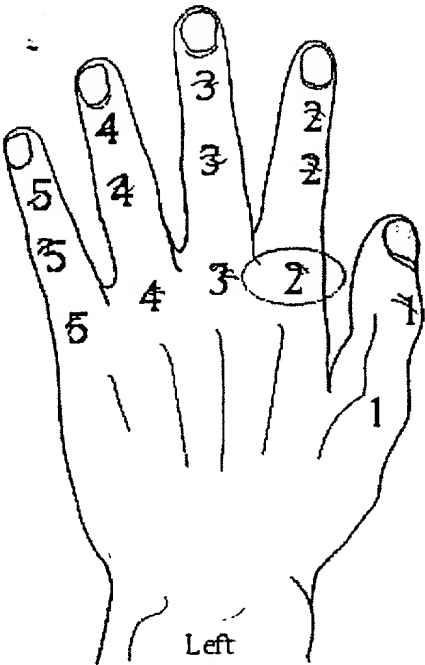
FIG. 6

Physical exam HTML v1.12\_page7 - Microsoft Internet Explorer

ReCare Helen Black

Physical Exam

Musculoskeletal Exam



Left

Whole Body View



Drawn On Site

☒ Abrasions of Neck

Test Again Done

FIG. 7

Physical exam HTML v1.12\_page9 - Microsoft Internet Explorer

ReCare  Helen Black  [Home](#)

## Physical Exam

ACTIVE

PROBLEM

RESULTS

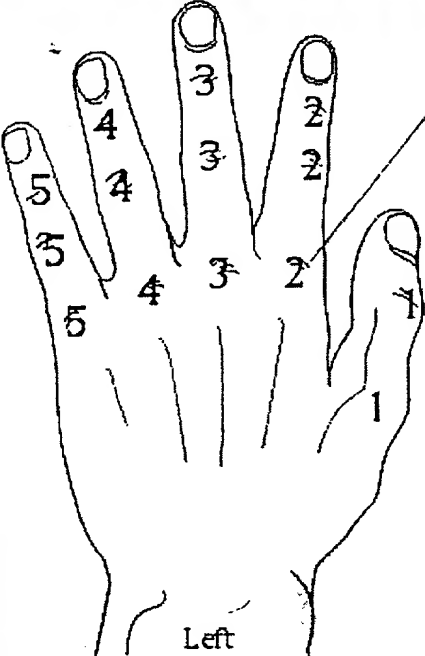
PROGRES

CORRESP

REFERENCE

INSURAN

### Musculoskeletal Exam




Left

[Whole Body View](#)

[Drawn Details](#)

#### 2nd Left MCP Findings

- ☐ Abrasions...
- ☐ Contusions...
- ☐ Lacerations...
- ☒ Echymosis...
- ☐ Hematomas...
- ☐ Masses...
- ☐ Dislocations...
- ☐ Swelling...
- ☐ Deformity...
- ☐ Fractures...
- ☐ Contractures...
- ☐ Stiffness...



[Drill Down](#)

[Procedures](#)

[Change System](#)

[Done](#)

- ☒ Abrasions of Neck
- ☒ Multiple contusions of left fingers
- ☒ Echymosis of 2nd left MCP

[Back](#)

[Done](#)

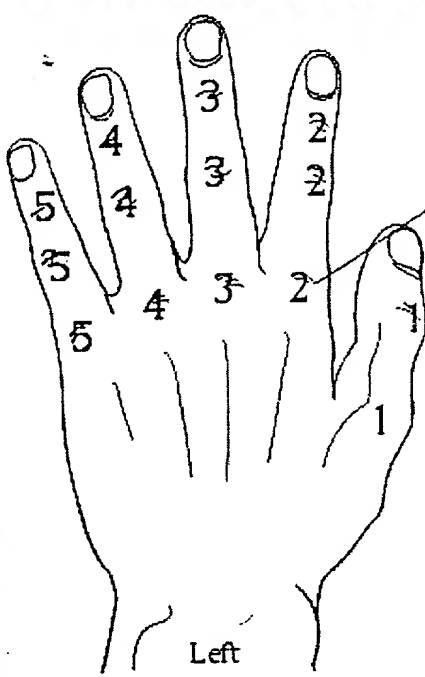
FIG. 8

Physical exam HTML v1.12\_page10 - Microsoft Internet Explorer

ReCare Helen Black

Physical Exam

Musculoskeletal Exam



Left

Whole Body View

Draw on Graphic

Change System

- Skin
- Musculoskeletal
- Skin and musculoskeletal

Drill Down  
Procedures  
Change System

Done

☒ Abrasions of Neck

☒ Multiple contusions of left fingers

☒ E chyn o sis of 2nd left MCP

Text Edit Done

FIG. 9

ReCare Helen Black

## Physical Exam

### Skin Exam



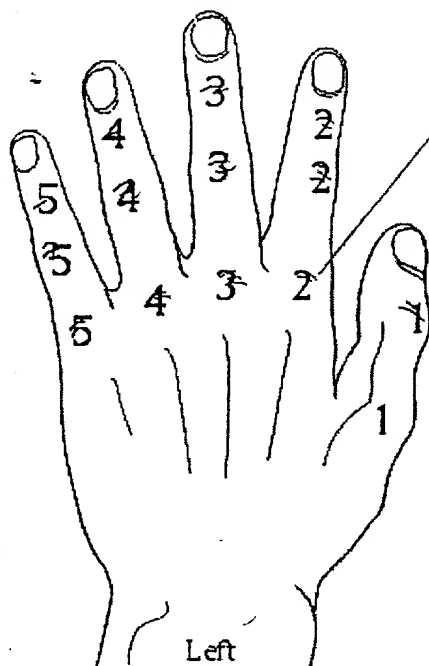

Whole Body View

Draw on Graphic

#### Skin - Left 2nd MCP

- ☐ Abrasions...
- ☐ Calor...
- ☐ Contusions...
- ☐ Discoloration...
- ☐ Dryness...
- ☐ Echymosis...
- ☐ Erythema...
- ☐ Excoriations...
- ☐ Fissures...
- ☐ Hematomas...
- ☐ Lacerations...
- ☐ Lichenification...
- ☐ Macules...
- ☐ Papules...



Drill Down

Procedures

Change System

Done

- ☒ Abrasions of Neck
- ☒ Multiple contusions of left fingers
- ☒ Echymosis of 2nd left MCP

Re-examine

Stop

FIG. 10

Physical exam HTML v1.12\_page14 - Microsoft Internet Explorer

ReCare Helen Black

# Physical Exam

## Musculoskeletal Exam

### Neck Findings

- ☒ Abrasions...
- ☐ Contusions...
- ☐ Lacerations...
- ☐ Echinosis...
- ☐ Hematomas...
- ☐ Masses...
- ☐ Dislocations...
- ☐ Swelling...
- ☐ Deformity...
- ☐ Fractures... Done
- ☐ Contractures...

Drill-Down Procedures  
Change System

Done

- ☒ Abrasions of Neck
- ☒ Multiple contusions of left fingers
- ☒ Echinosis of 2nd left MCP
- ☒ Calor of 2nd left MCP

Results Done

FIG. 11

ReCore



Helen Black



Home

# Physical Exam

## Musculoskeletal Exam

ACTIVE

PROBLEM

RESULTS

PROGRESS

COURSE

REFERENCE

INSURANCE



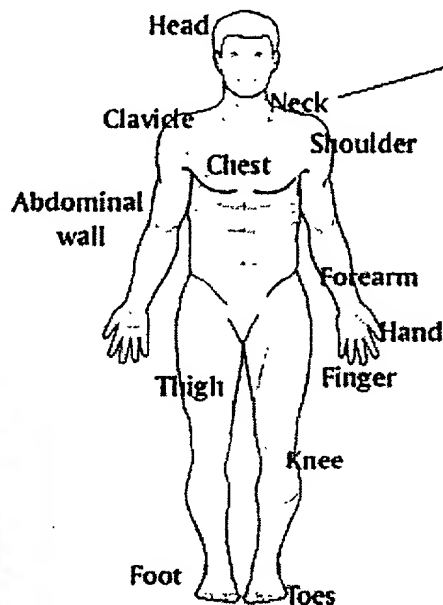

### Neck Procedures

- Central Line
- FNA thyroid
- FNA thyroid nodule
- FNA lymph node
- FNA mass
- I&D
- Suture
- Suture removal



Drill Down  
Procedures  
Change System

Date

- ☒ Abrasions of Neck
- ☒ Multiple contusions of left fingers
- ☒ E chym osis of 2nd left MCP
- ☒ Calor of 2nd left MCP

ReCore

Page

FIG. 12

Graphic1 - Microsoft Internet Explorer

ReCare Helen Black Home

## Procedures

### Central Line Placement

<b>Informed Consent</b>	<b>Estimated Blood Loss</b>
<input type="radio"/> Yes	<input type="radio"/> X cc
<input type="radio"/> No	<b>Complications</b>
<b>Location</b>	<input type="radio"/> None
<input type="radio"/> Right Int. Jugular	<input type="radio"/> Excessive blood loss
<input type="radio"/> Left Int. Jugular	<input type="radio"/> Pneumothorax
<input type="radio"/> Right subclavian	<input type="radio"/> Hematoma
<input type="radio"/> Left subclavian	<b>Post-Procedure CXR</b>
<b>Catheter type</b>	<input type="radio"/> No Pneumothorax
<input type="radio"/> single lumen	<input type="radio"/> Pneumothorax noted
<input type="radio"/> triple lumen	<input type="radio"/> Hemothorax
<b>Sterile Technique</b>	<input type="radio"/> Line in good position
<input type="radio"/> Yes	<input type="radio"/> Line malpositioned
<input type="radio"/> No	<input type="radio"/> Other
<b>Anesthesia</b>	
<input type="radio"/> Lidocaine	

Fig. 13

ReCore



Helen Black



Home

## Physical Exam

### Musculoskeletal Exam

ACTIVE

PROBLEM

RESULTS

PROGRESS

CORRESP

REFEREN

INSURAN



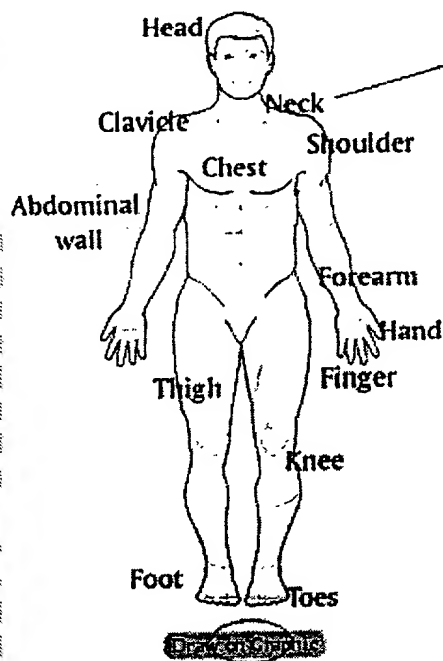

#### Neck Procedures

- Central Line
- FNA thyroid
- FNA thyroid nodule
- FNA lymph node
- FNA mass
- I&D
- Suture
- Suture removal



Drill Down

Procedures

Change System

Done

- ☒ Abrasions of Neck
- ☒ Multiple contusions of left fingers
- ☒ Echinymosis of 2nd left MCP
- ☒ Calor of 2nd left MCP

Back to Top

Done

Fig. 14

ReCare

Helen Black

Home

# Graphical Annotation - Whole Body - Musculoskeletal



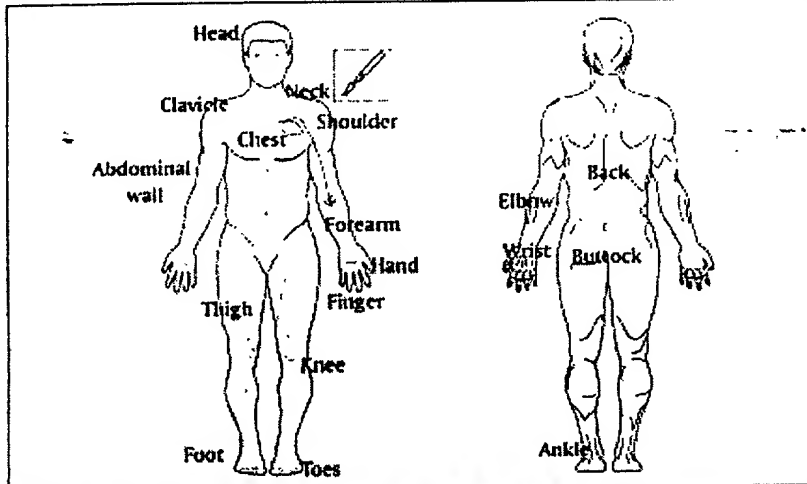

## Select Images to Markup



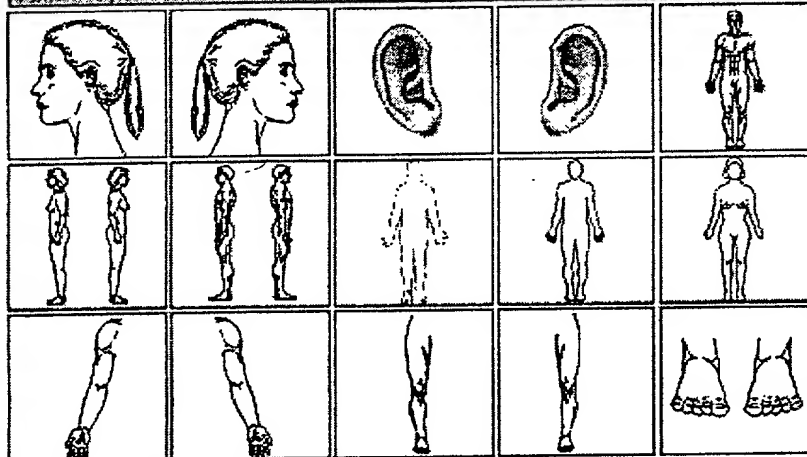

More Images...



FIG. 15

ReCare



Helen Black

Home

## Physical Exam

### Musculoskeletal Exam

ACTIVE  
PROBLEM  
RESULTS  
PAST  
PROGRES  
CORRESP  
REFEREN  
INSURAN



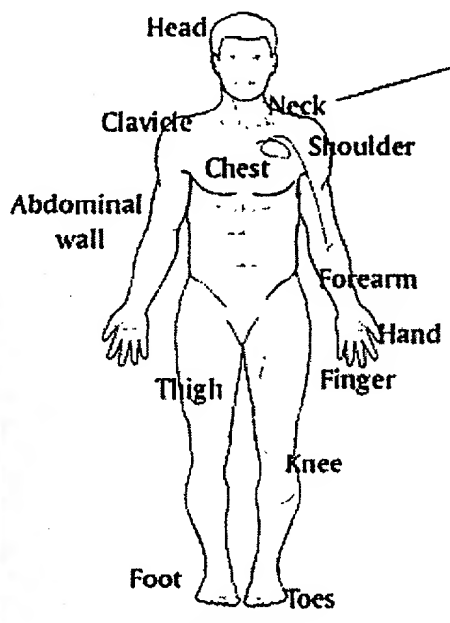

Drawn Graphic

#### Neck Procedures

- Central Line
- FNA thyroid
- FNA thyroid nodule
- FNA lymph node
- FNA mass
- I&D
- Suture
- Suture removal



Drill Down  
Procedures  
Change System

Date

- ☒ Abrasions of Neck
- ☒ Multiple contusions of left fingers
- ☒ Edymosis of 2nd left MCP
- ☒ Calor of 2nd left MCP



FIG. 16

ReCare

Helen Black

## Physical Exam

### Skin Exam



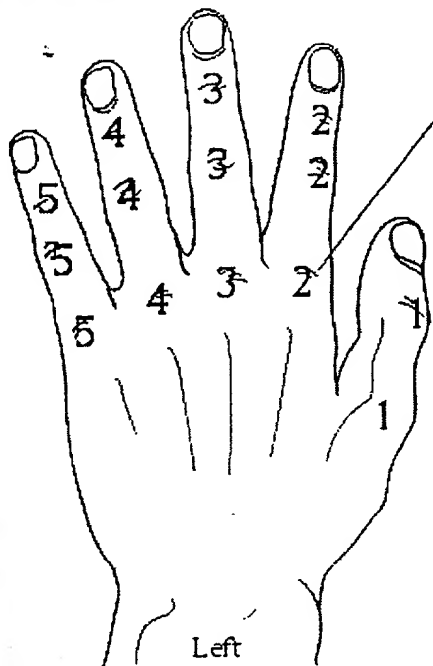

Left

Whole Body View

Draw on Graphic

#### Skin - Left 2nd MCP

- ☐ Abrasions...
- ☒ Calor...
- ☐ Contusions...
- ☐ Discoloration...
- ☐ Dryness...
- ☐ Echymosis...
- ☐ Erythema...
- ☐ Excoriations...
- ☐ Fissures...
- ☐ Hematomas...
- ☐ Lacerations...
- ☐ Lichenification...
- ☐ Macules...
- ☐ Papules...



Drill Down

Procedures

Change System

Date

- ☒ Abrasions of Neck
- ☒ Multiple contusions of left fingers
- ☒ Echymosis of 2nd left MCP
- ☒ Calor of 2nd left MCP

Print Results

Done

FIG. 17

ReCare

Helen Black



## Physical Exam

### Musculoskeletal Exam



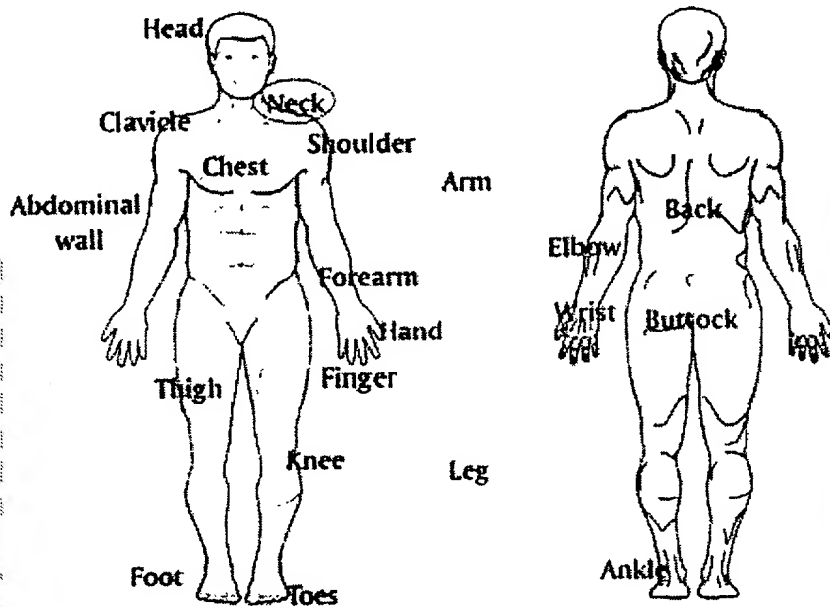

Draw on Graphs

- ☒ Abrasions of Neck
- ☒ Multiple contusions of left fingers
- ☒ Echinosis of 2nd left MCP
- ☒ Calor of 2nd left MCP

Test Results

Done

FIG. 18

## Annotate Right Femur Fracture

### Finding modifiers:

- ☒ Simple fracture
- ☐ Compound fracture

### Additional Annotations:

- ☐ Sports injury
- ☐ Motor vehicle injury
- ☒ Injured by fall while walking



*Slipped on ice*

Done

FIG. 19

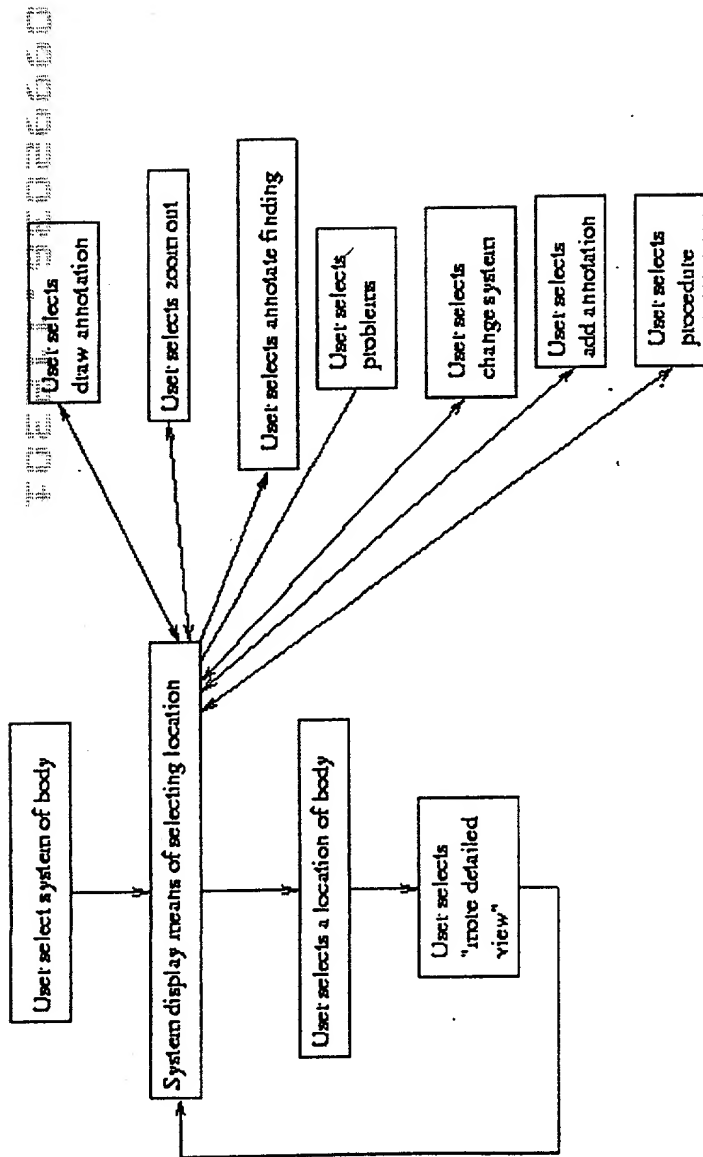

FIG. 20

FIG. 21

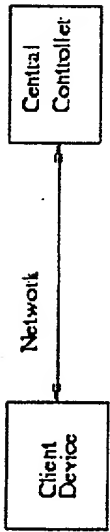

FIG. 21

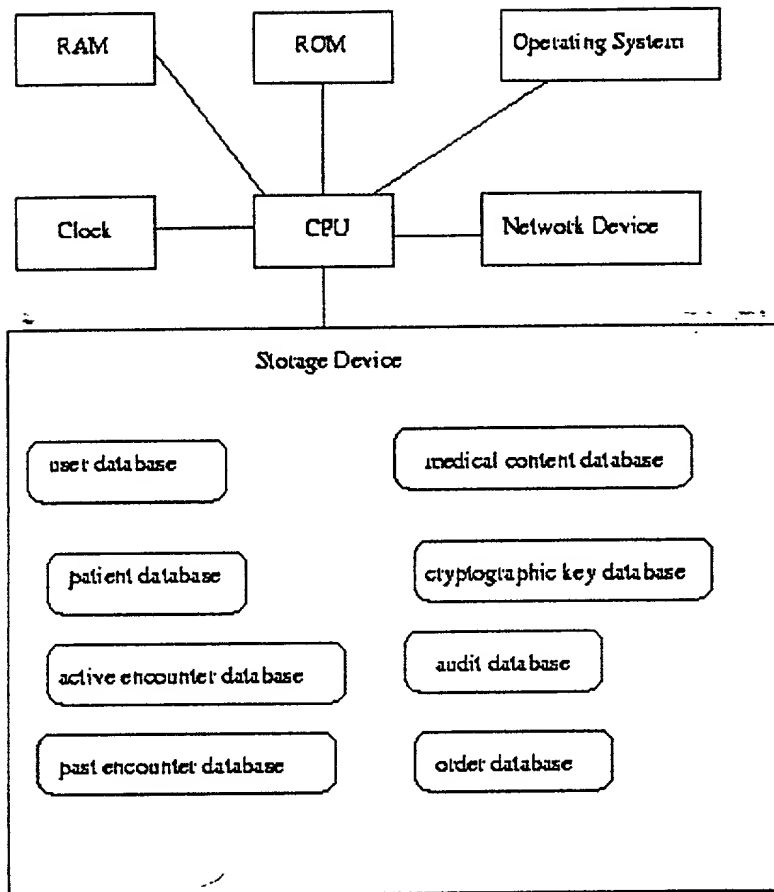

FIG. 22 Central Controller

FIG. 22

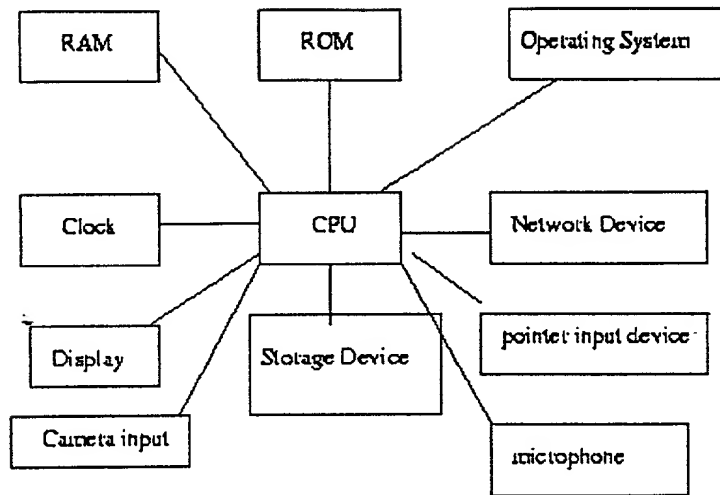

FIG. 23 Client Device

FIG. 23

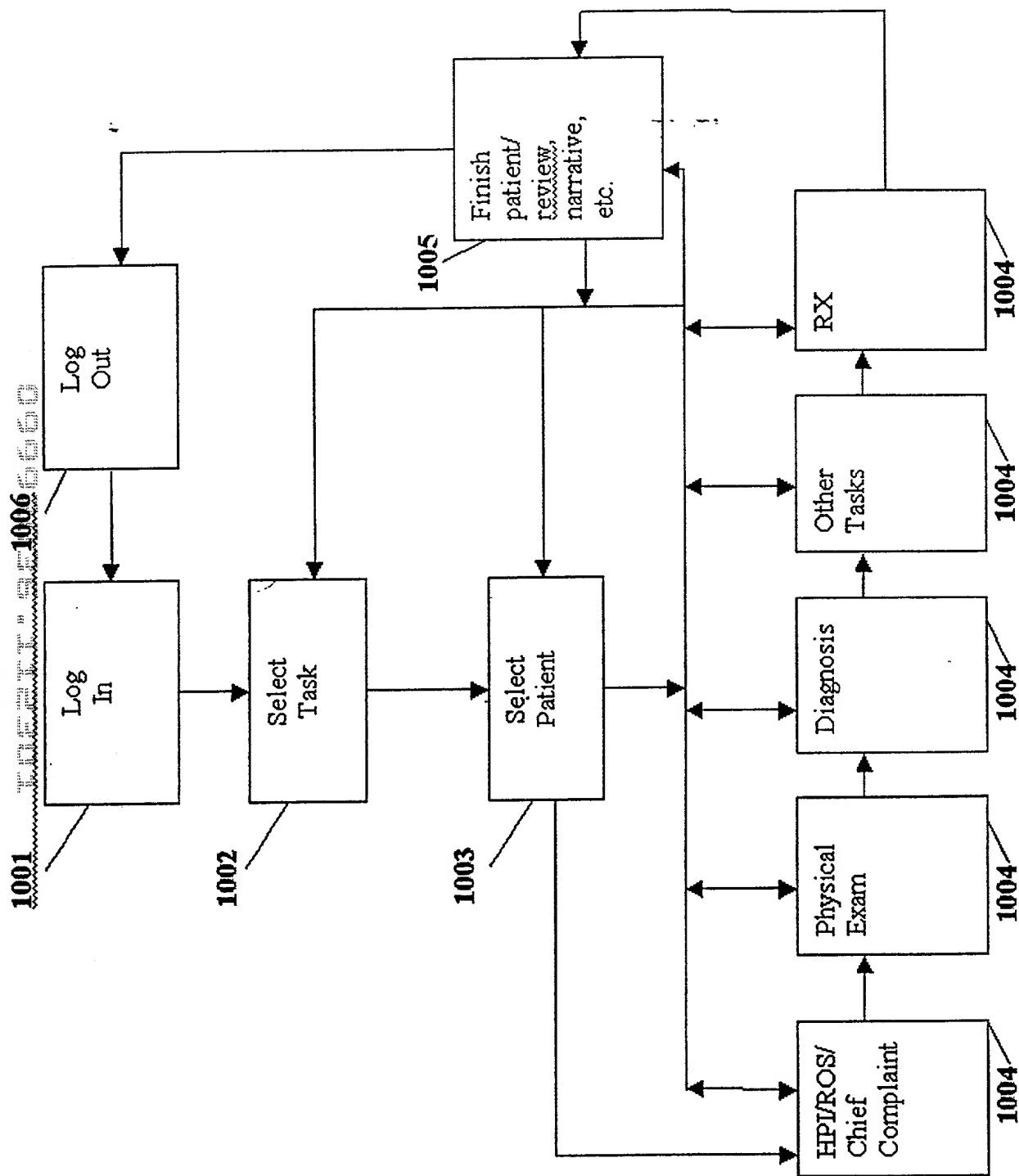

FIG. 24

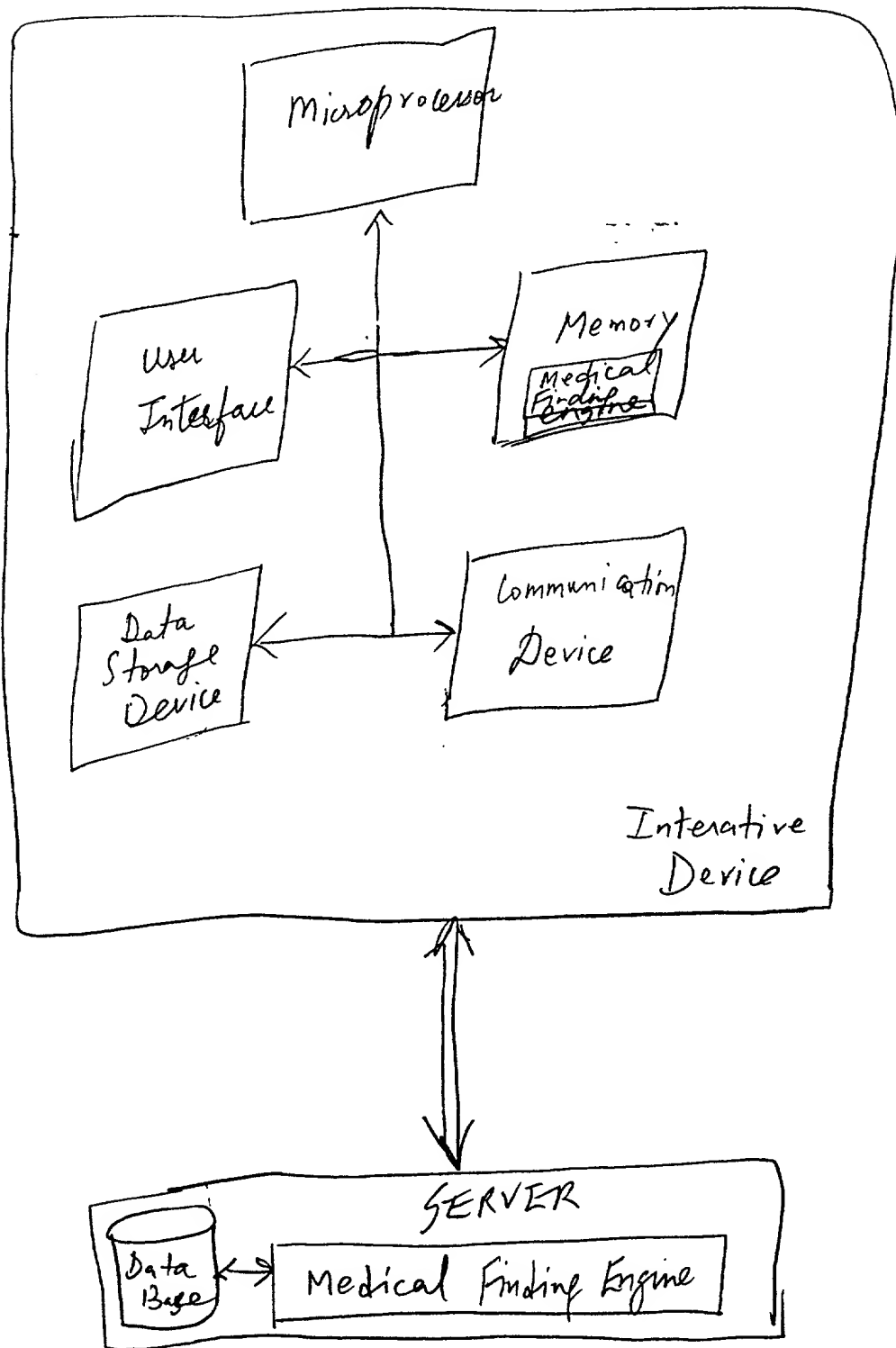

FIG. 25

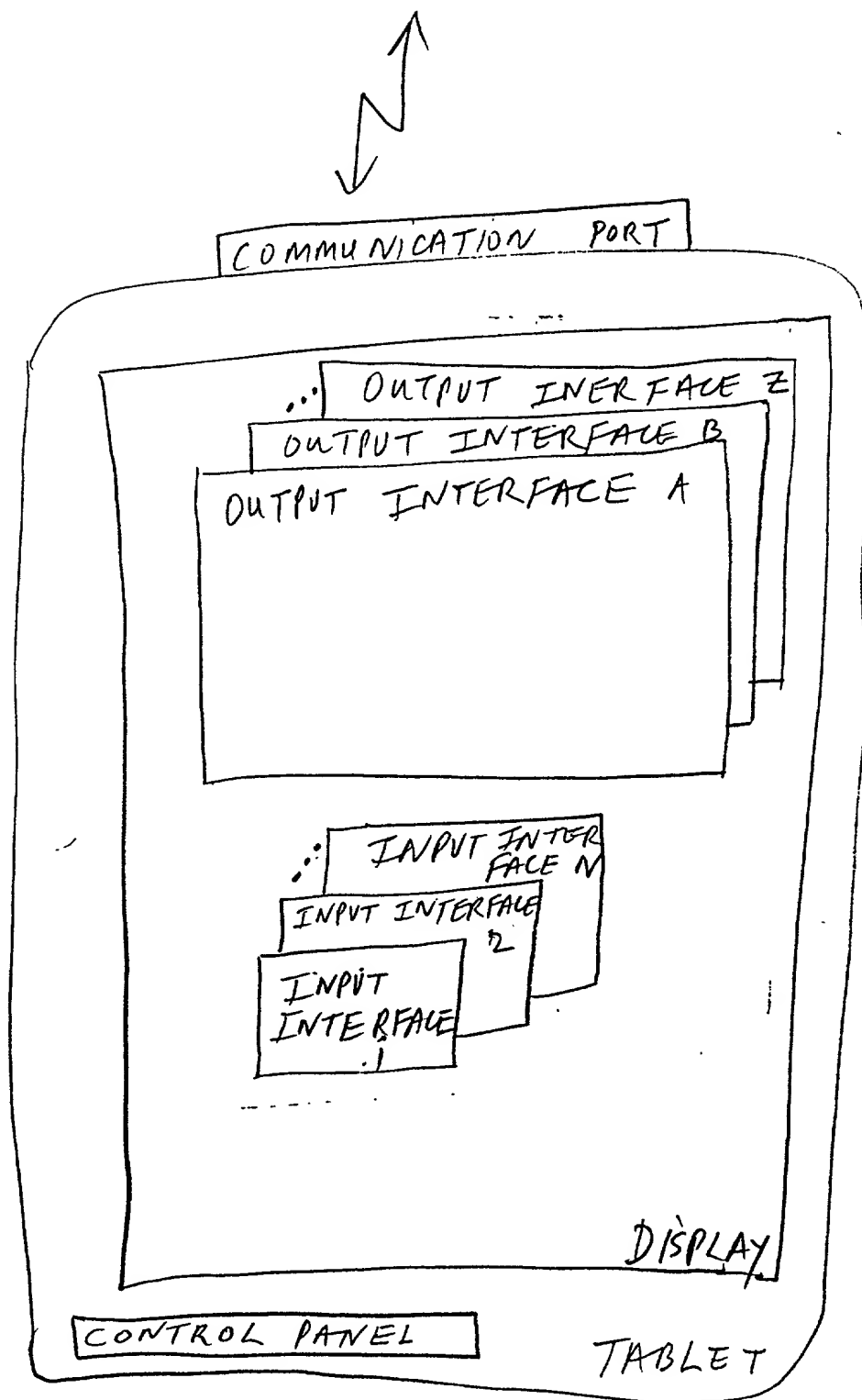

FIG. 26

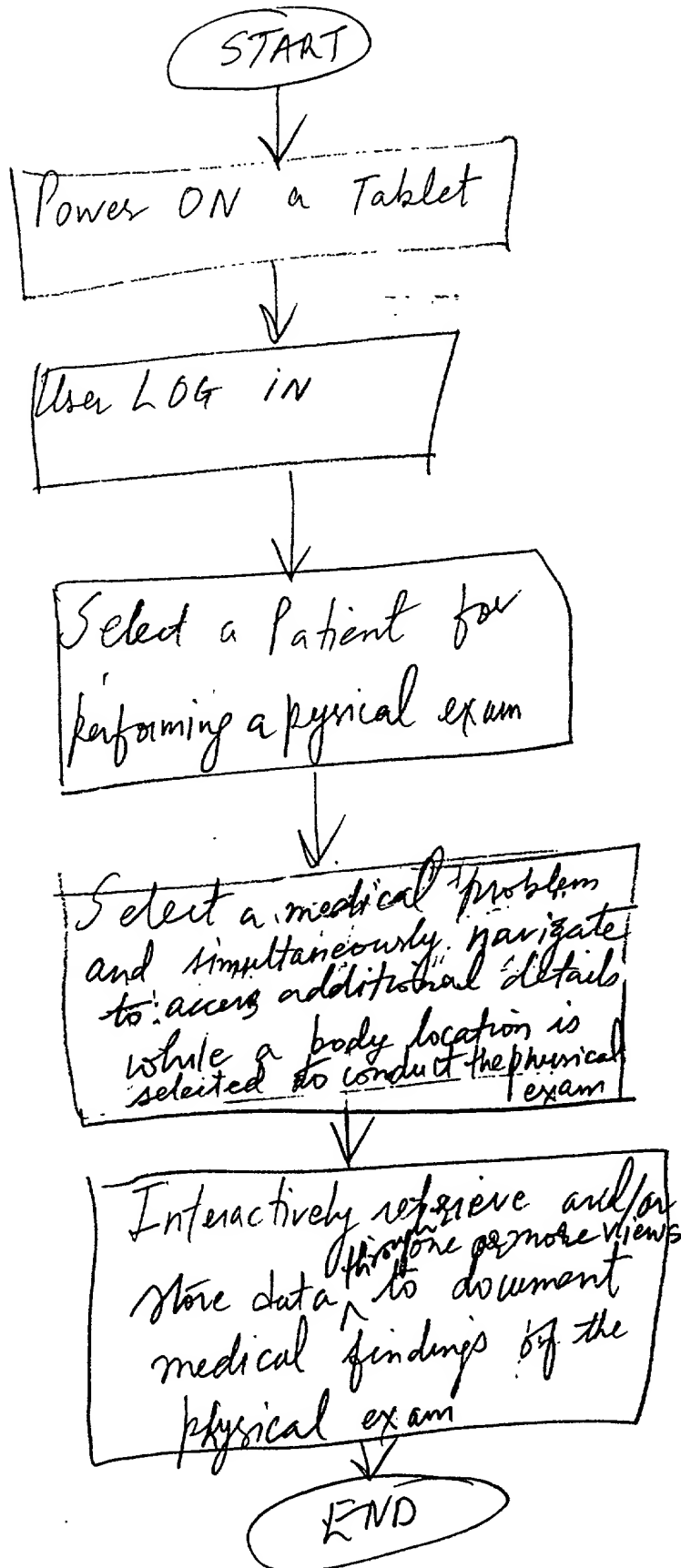

FIG. 27